Quest Journals Journal of Medical and Dental Science Research Volume 3~ Issue 5 (2016) pp: 19-22 ISSN(Online) : 2394-076X ISSN (Print):2394-0751 www.questjournals.org





# Biometric Parameters of Pseudoexfoliative Eyes With Occludable As Well As Open Angles

Dr. Praveen V\*, Dr. Anita T. Girish, Dr. Ankush Weginwar (Department of ophthalmology, JSS Medical College / JSS university, India)

Received 08 June, 2016; Accepted 29 June, 2016 © The author(s) 2016. Published with open access at <u>www.questjournals.org</u>

## ABSTRACT:-

Aim: To compare biometric parameters of eyes with Pseudoexfoliation and occludable as well as open angles. Methods: This prospective study carried out at JSS Hospital, Mysore consisted of 100 consecutive patients with Pseudoexfoliation who presented to the outpatient department between January 2015 to December 2015. Ocular evaluation along with Axial length, Anterior chamber depth, Lens thickness measured by contact A scan was done for eyes with occludable as well as open angles. Relative lens position which characterizes the relative position of the centre of the lens in the eye was calculated

**Results:** Male to Female ratio was nearly 3:2. Mean Anterior chamber depth in pseudoexfoliative eyes with open and occludable angles was found to be  $2.46\pm0.44$ mm and  $2.18\pm0.4$ mm respectively. Mean lens thickness in pseudoexfoliative eyes with open and occludable angles was found to be  $4.28\pm0.54$ mm and  $4.56\pm0.21$ mm respectively. Mean Relative lens position in pseudoexfoliative eyes with open and occludable angles was found to be  $2.23\pm0.28$  and  $2.08\pm0.12$  respectively.

*Conclusion:* Progression of cataract and (or) zonular instability leads to the development of occludable angles in Pseudoexfoliative eyes.

Keywords: Anterior chamber depth, Lens thickness, occludable angle, Pseudoexfoliation, Relative lens position

## I. INTRODUCTION

Pseudoexfoliation syndrome may be defined as a discrete clinical entity characterized by the synthesis and deposition of fine white granular material, upon and within ocular and orbital tissues. [1]

Glaucoma associated with Pseudoexfoliation has been primarily reported as the open-angle type and angleclosure glaucoma is considered much less common. Clinically shallow anterior chamber depth is associated with occludable angles in patients with Pseudoexfoliation. [2]

The purpose of this study is to compare biometric parameters of eyes with Pseudoexfoliation and occludable as well as open angles.

## II. METHODS

This prospective study was carried out at JSS Hospital, Mysore. The study population consisted of 100 consecutive patients with Pseudoexfoliation who presented to the outpatient department between January 2015 to December 2015.

The diagnosis of Pseudoexfoliation was made based on:

- Deposition of Pseudoexfoliation material on the pupillary margin.
- Deposition of Pseudoexfoliation material on the anterior capsule of lens.

Preferably Right eye of the patient was considered for the study. Left eye was considered if right eye was pseudophakic.

Patients were then subjected to following Ophthalmic evaluation:

• Recording of relevant ocular history, recording of visual acuity for distance using Snellen's chart.

\*Corresponding Author: Dr. Praveen V\*,

(Department of ophthalmology, JSS Medical college / JSS university, India)

- Gonioscopy was performed with sussman 4-mirror goniolens. Occludable angle was diagnosed if the pigmented trabecular meshwork was not visible in more than 180° of the angle in dim illumination.
- Axial length, Anterior chamber depth and lens thickness was measured using contact A-scan.
- Relative lens position which characterizes the relative position of the centre of the lens in the eye (calculated distance from the center of the lens to the corneal endothelium) was calculated as follows:

Relative lens position = Anterior Chamber Depth (ACD) +  $\frac{1}{2}$  lens thickness (LT) X 10 Axial length (AXL)

The Chi-square significant/Fisher Exact test was carried out to find out significance of proportions between mean Anterior chamber depth, mean Lens thickness, mean Relative lens position in Pseudoexfoliative eyes with occludable and open angles.

## III. RESULTS

In this prospective study there were 100 patients (eyes) with the evidence of Pseudoexfoliation. This included 62 eyes with open angles and 38 eyes with occludable angles.

## 3.1 Age and Gender distribution

The age and gender distribution of the subjects enrolled in the study was as below: (Table 1).

Table 1. Age and Gender distribution								
Age in years	Female		Male		Total			
	Open angle	Occludable angle	Open angle	Occludable angle				
40-50	1	1	1	1	4			
51-60	12	4	13	7	36			
61-70	14	7	16	10	47			
>71	1	3	4	5	13			
Total	28	15	34	23	100			

Table	1۰	Δσe	and	Gender	distribution
I able	т.	Age	anu	Genuer	uisti ibution

There was a linear increase in the number of Pseudoexfoliation patients with age upto the age of 70 years. Most of the patients were seen in the 61-70 years age group. There were more males with Pseudoexfoliation than females in the study (57 Males vs. 43 Females). Patients with Pseudoexfoliation and occludable angles were slightly older than those with Pseudoexfoliation and open angles.

#### 3.2. Mean Anterior Chamber Depth in Pseudoexfoliative eyes with open and occludable angles

Mean Anterior chamber depth in patients with pseudoexfoliative eyes with open and occludable angles was found to be  $2.46\pm0.44$ mm and  $2.18\pm0.40$ mm and this was statistically significant (p<0.05). (Fig 1).

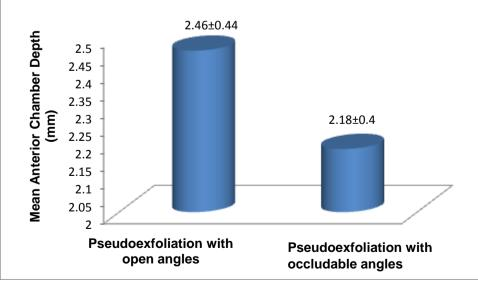

Fig 1. Mean Anterior Chamber Depth in Pseudoexfoliative eyes

#### 3.3 Mean Lens thickness in Pseudoexfoliative eyes with open and occludable angles

Mean lens thickness in patients with pseudoexfoliative eyes with open and occludable angles was found to be  $4.28\pm0.54$ mm and  $4.56\pm0.21$ mm and this was statistically significant (p<0.05). (Fig 2).

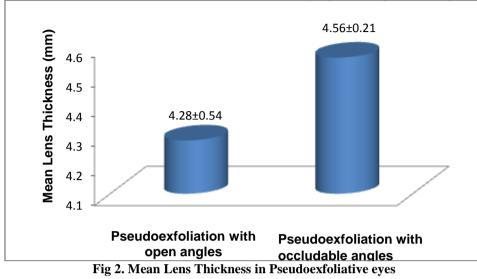

## 3.4 Mean Relative lens position in Pseudoexfoliative eyes with open and occludable angles

Mean Relative lens position in patients with pseudoexfoliative eyes with open and occludable angles was found to be  $2.23\pm0.28$  and  $2.08\pm0.12$  and this was found to be statistically significant (p<0.05). (Fig 3).

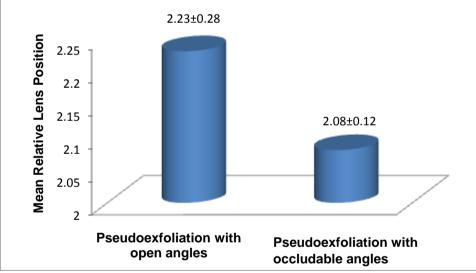

Fig 3. Mean Relative Lens Position in Pseudoexfoliative eyes

## IV. DISCUSSION

#### 4.1 Age distribution

The incidence of Pseudoexfoliation increased gradually with age in this study. This is similar to most other studies in India (Arvind H, Raju P et al) [3] and also in other countries (Forsius et al(Scandinavia)[4], Kozobolis VP, Papatzanaki M et al (Greece) [5]. Patients with Pseudoexfoliation and occludable angles were slightly older than those with Pseudoexfoliation and open angles. This is similar to study done by Damji et al [6].

## 4.2 Gender Distribution

Males predominated in this study. In Aasved's (1969) [7] large series collected from Norway, England and Germany, female Pseudoexfoliation patients were in the majority but the gender difference was not statistically significant In Southern Europe, males were found in the majority (Montanes JM, Paredes AA et al Spain [8] 1989; Konsta et al Greece [9] 1996).

Most reports from dry and hot countries where the radiation from the sun is strong, show exfoliation syndrome to be more common in males, such as in India (Sood, 1968) [10], in Pakistan (Mohammed S and

Kazmi N 1986) [11] Saudi Arabia (Summanen P and Tonjum M 1988) [12] But Arvind H, Raju P et al found a higher incidence in females, which however was not statistically significant [3].

#### 4.3 Anterior Chamber Depth

Mean Anterior chamber depth in pseudoexfoliative eyes with occludable angles was found to be shallow than eyes with open angles. Damji et al [6] in their study found Mean Anterior Chamber Depth was lower in pseudoexfoliation and occludable angles (1.88mm) than in eyes with pseudoexfoliation and open angles (2.37mm).

## 4.4 Lens thickness

Mean lens thickness in pseudoexfoliative eyes with occludable angles was found to be thicker than eyes with occludable angles. Damji et al [6] in their study had a similar finding.

#### 4.5 Relative lens position

In our study, relative lens position in pseudoexfoliative eyes with occludable angles was found to be low than eyes with open angles. Damji et al [6] in their study found relative lens position was lower in pseudoexfoliation and occludable angles (2.27) than in eyes with pseudoexfoliation and open angles (2.31).

#### V. CONCLUSION

Pseudoexfoliative eyes with occludable angles had thicker lens and shallow anterior chamber depth than Pseudoexfoliative eyes with open angles. Progression of cataract and (or) zonular instability leads to the development of occludable angles in Pseudoexfoliative eyes.

#### REFERENCES

- [1]. Morrison, Green. Light microscopy of the exfoliation syndrome. Acta Ophthalmol Scand (Suppl).1988; 184: 5-27.
- [2]. Layden WE, Shaffer R. Exfoliation syndrome. Am J Ophthalmol 1974;78:835–41.
- [3]. H. Arvind P. Raju. Pseudoexfoliation in South India. Br J Ophthalmol 2003; 87: 1321-23.
- [4]. H. Forsius . Exfoliation syndrome in various ethnic populations. Acta Ophthalmol (Suppl), 1988; 184: 71-85.
- [5]. V. P. Kozobolis, M. Papatzanaki. Epidemiology of pseudoexfoliation in the island of Crete (Greece). Acta Ophthalmol Scand. 1997 Dec; 75(6): 726-9.
- [6]. Damji KF, Chialant D, et al. Biometric characteristics of eyes with exfoliation syndrome and occludable as well as open angles and eyes with primary open-angle glaucoma. Can J Ophthalmol. 2009; 44 (1): 70-75.
- H. Aasved. The geographical distribution of fibrillopathia epitheliocapsularis: So-called senile exfoliation or pseudoexfoliation of the anterior lens capsule. Acta Ophthalmol (Copenh). 1969; 47: 792-810.
- [8]. J. M. Montanes, A. A. Paredes. Prevalence of pseudoexfoliation syndrome in the Northwest of Spain. Acta Ophthalmol Scand (Copenh). 1989; 67: 383-385.
- [9]. A. G. P. Konstas, D. A. Mantziris. Effect of timolol on the diurnal intraocular pressure in exfoliation and primary open angle glaucoma. Arch Ophthalmol (Copenh). 1997; 115: 975-9.
- [10]. N. N. Sood, A. Ratnaraj. Pseudoexfoliation of the lens capsule. Orient Arch Ophthalmol. 1986; 6: 62.
- S. Mohammed, N. Kazmi. Subluxation of the lens and ocular hypertension in exfoliation syndrome. Pakistan J Ophthalmol. 1986; 2: 77-78.
- [12]. P. Summanen, M. Tonjum. Exfoliation syndrome among Saudis. Acta Ophthalmol Scand (Copenh) Suppl. 1988; 184 (66): 107-111.